

Haematolymphoid neoplasms: IHC for diagnostic use

**Stephen Hamilton-Dutoit
Institute of Pathology
Aarhus University Hospital**

Haematolymphoid Neoplasms:

What are they?

Haematolymphoid Neoplasms: Leukaemia vs Lymphoma

CLONAL LYMPHOID MALIGNANCIES

Bone marrow



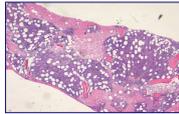

Leukaemia

Blood

- Lymph node
- Extranodal site



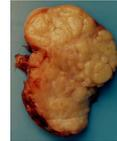

Lymphoma

Haematolymphoid Neoplasms:

How common are they?

Malignant lymphoproliferative diseases

- Malignant lymphoma
- Leukaemia
 - Acute lymphoblastic leukaemia
 - Chronic lymphocytic leukaemia (CLL)
- Ca. 1,600 per year in DK
- > 1,300,000 per year in the world (?)
- 5th commonest cancer globally

Age & sex: Non-Hodgkin lymphoma (UK)



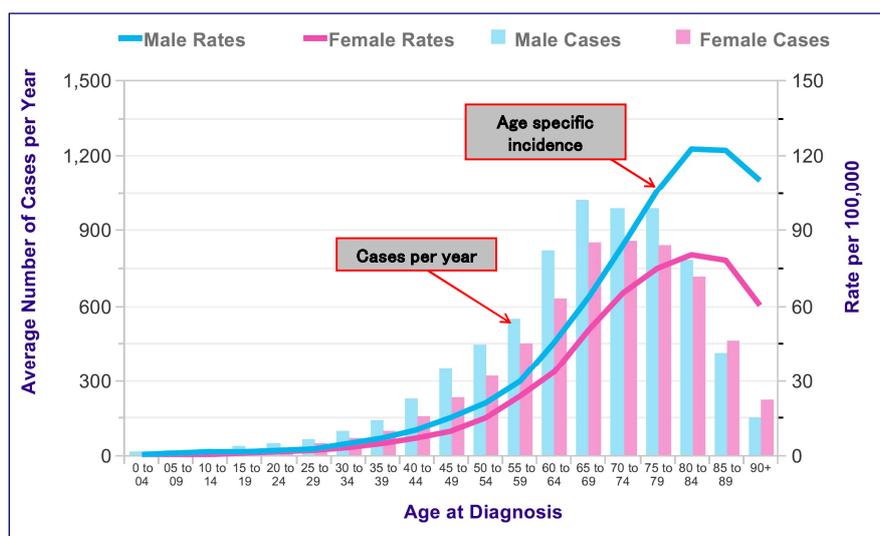

Non-Hodgkin lymphoma (NHL) incidence trends over time (UK)



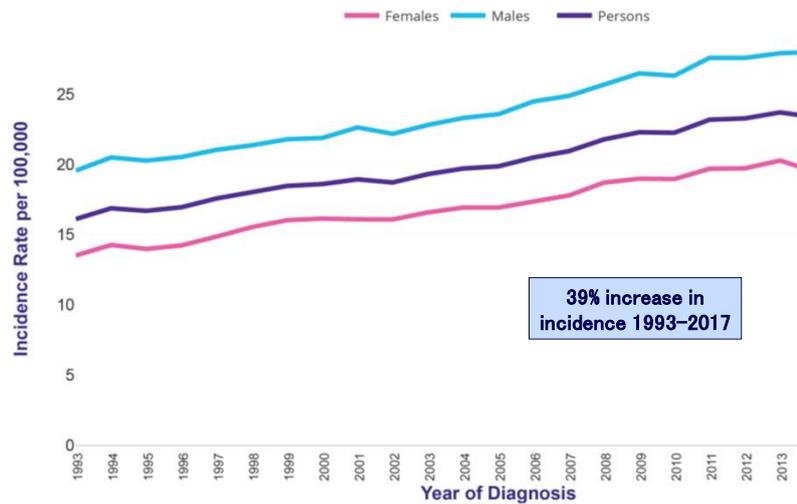

Malignant lymphoproliferative diseases

What causes them?

Largely unknown.....but involves:

- **Changes in genes**
 - e.g. mutations, translocations
 - inherited – radiation – chemicals – infections – sporadic
- **Changes in the immune system**
 - immune deficiencies
 - autoimmune diseases
 - chronic infections

Haematolymphoid Neoplasms:

What causes them?

HEALTH • CALIFORNIA
Jury Awards \$289 Million to Man Who
Blames Monsanto's Roundup for Cancer



Glyphosate-based herbicides

Haematolymphoid Neoplasms:

How are they classified?

Haematolymphoid Neoplasms:

How are they classified?

IHC is essential in all cases!



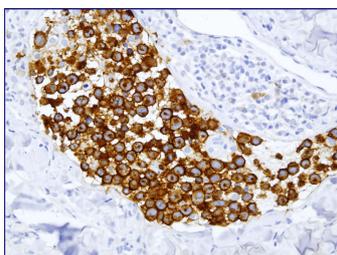

Thomas Hodgkin 1798–1866



ON SOME
MORBID APPEARANCES
OF
THE ABSORBENT GLANDS
AND
SPLEEN.
BY DR. HODGKIN.
PRESENTED
BY DR. R. LEE.
READ JANUARY 10TH AND 24TH, 1832.

The morbid alterations of structure which I am about to describe are probably familiar to many



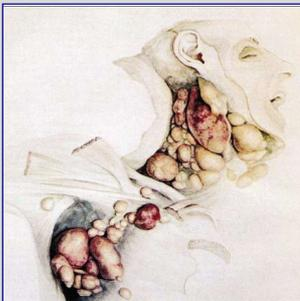

Thomas Hodgkin – dissection
(Prof. Robert Carswell)

Thomas Hodgkin 1798-1866



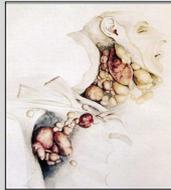

ON SOME
MORBID APPEARANCES
OF
THE ABSORBENT GLANDS
AND
SPLEEN.
BY DR. HODGKIN.
PRESENTED
BY DR. R. LEE.
READ JANUARY SEVEN AND EIGHT, 1842.
The morbid alterations of structure which I am
about to describe are probably familiar to many

Hodgkin's original case:
abdominal nodes



Gordon Museum,
King's College London

Thomas Hodgkin 1798-1866

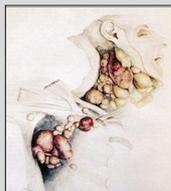

ON SOME
MORBID APPEARANCES
OF
THE ABSORBENT GLANDS
AND
SPLEEN.
BY DR. HODGKIN.
PRESENTED
BY DR. R. LEE.
READ JANUARY SEVEN AND EIGHT, 1842.
The morbid alterations of structure which I am
about to describe are probably familiar to many

Hodgkin's original
case: CD15 (1991)



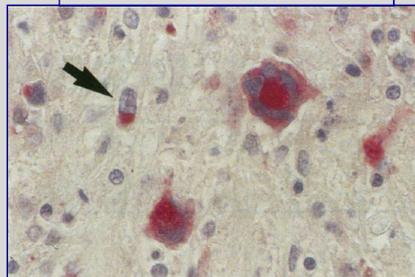

Paraffin-embedded tissue of one of the original cases by Thomas Hodgkin
immunostained with CD15 (David Mason)



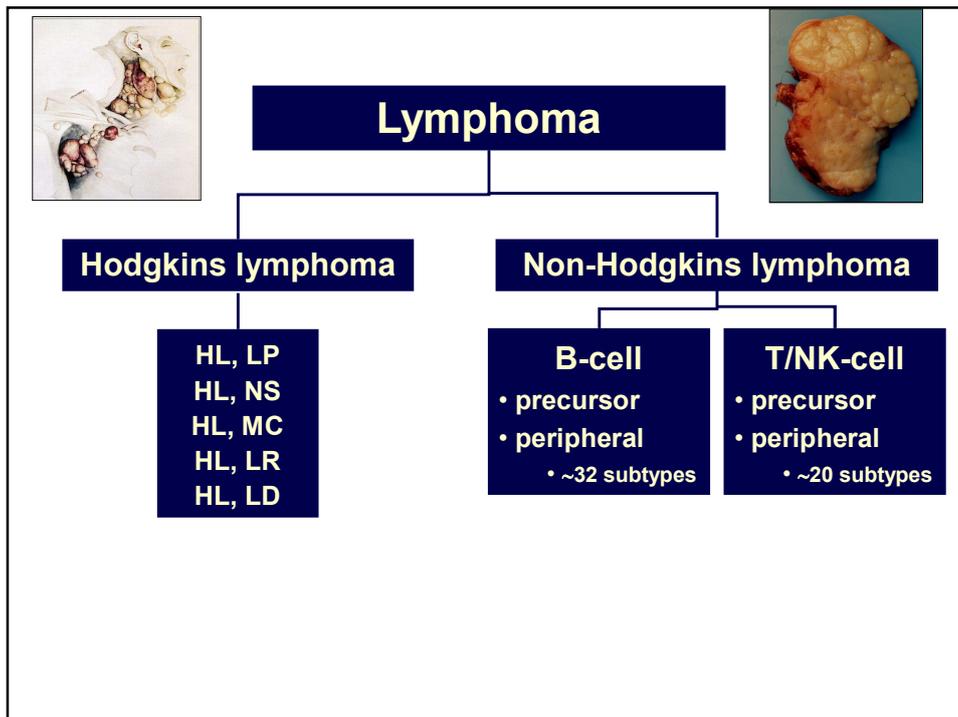

Lymphoma Classification

- Previously many different classifications
- Then one widely accepted classification – 25 year consensus (WHO – 2016) 😊

WHO Classification of Tumours of Haematopoietic and Lymphoid Tissues

Steven H. Swerdlow, Elias Campo, Nancy Lee Harris, Elaine S. Jaffe, Stefano A. Pileri, Harald Stein, Jürgen Thiele, Daniel A. Arber, Robert P. Hasserjian, Michelle M. Le Beau, Attilio Orzi, Rainer Siebert

Lymphoma Classification

- Previously many different classifications
- Then one widely accepted classification – 25 year consensus (WHO – 1982)
- Then one widely accepted classification – 25 year consensus (WHO – 2016) 😊
- Now again, two parallel classifications ☹️:
 - New WHO (5th. ed. 2022)
 - International Consensus Classification – ICC (SH/EAHP-sponsored) - 2022



Lymphoma Classification

- Disease entities based on:
 - Clinical features
 - Morphology
 - Immunophenotype
 - Molecular genetics



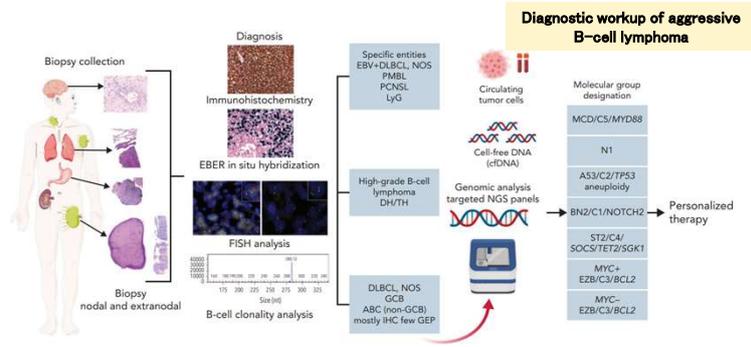

Lymphoma Classification

- Disease entities based on:

- Clinical features
- Morphology
- Immunophenotype
- Molecular genetics



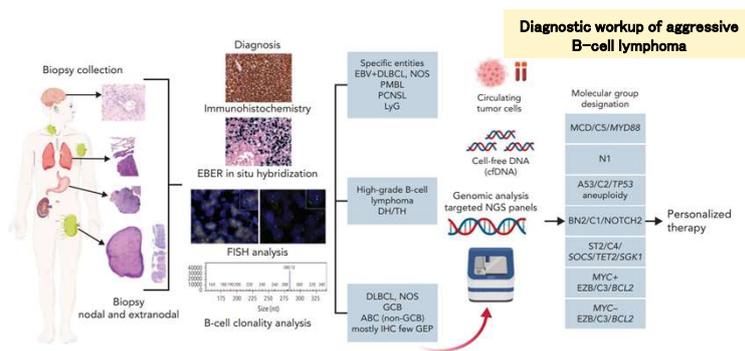

SEER data (USA) for the relative incidence of non-Hodgkin lymphomas

- Precursor Non-Hodgkin lymphoma, B-cell
- Chronic/Small lymphocytic leukemia/lymphoma
- Prolymphocytic leukemia, B-cell
- Mantle-cell lymphoma
- Lymphoplasmacytic lymphoma
- Waldenstrom macroglobulinemia
- DLBCL, NOS
- Intravascular large B-cell lymphoma
- Primary effusion lymphoma
- Mediastinal large B-cell lymphoma
- Burkitt lymphoma/leukemia
- Splenic MZL
- Extra nodal MZL, MALT
- Nodal MZL
- Follicular lymphoma
- Hairy-cell leukemia
- Plasmacytoma
- Multiple myeloma/plasma-cell leukemia
- Heavy chain disease
- NHL, B cell, NOS
- Precursor Non-Hodgkin lymphoma, T-cell
- Mycosis fungoides
- Szary syndrome
- Peripheral T cell lymphoma, NOS
- Angioimmunoblastic T-cell lymphoma
- Subcutaneous panniculitis-like T-cell lymphoma
- Anaplastic large cell lymphoma, T-cell or null-cell type
- Hepatosplenic T-cell lymphoma
- Enteropathy-type T-cell lymphoma
- Cutaneous T cell lymphoma, NOS
- Primary cutaneous anaplastic large cell lymphoma
- Adult T-cell leukemia/lymphoma
- NK/T-cell lymphoma, nasal-type/aggressive NK-cell leukemia
- T-cell large granular lymphocytic leukemia
- Prolymphocytic leukemia, T-cell
- NHL T cell NOS
- NHL, unknown lineage
- Precursor lymphoblastic leukemia/lymphoma, unknown lineage
- Prolymphocytic leukemia, unknown lineage
- NHL, NOS, unknown lineage



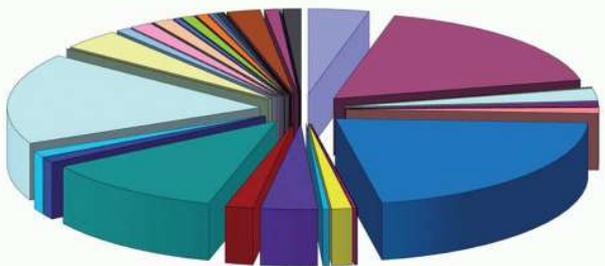

Why does it all have to be so complicated!?

Because of "Personalized Medicine" –

- Many subtypes of lymphoma are rare
- But.... they require specific treatments

Updated Lymphoma Classifications – 2022

Recent major immunophenotypic changes:

Diffuse large B-cell lymphoma

- COO – *cell of origin* analysis now required
 - to distinguish GCB vs ABC/non-GC types
 - either by gene expression profiling or **immunohistochemistry**
- IHC for MYC and BCL2 expression
 - to identify "*double-expressors*"
 - poorer prognosis (perhaps!)

Lymphoma frequencies



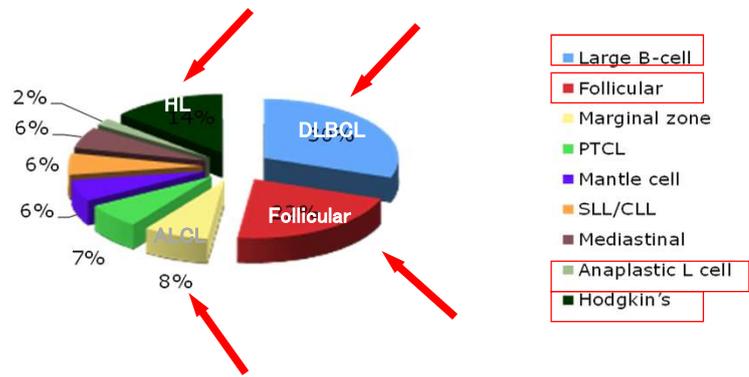

2002 SEER database. O'Connor

What is lymphoma?

- **Clonal malignancy**
 - → mutational events cause cells to freeze at a single stage of normal lymphocyte differentiation
- **Morphology, immunophenotype & molecular features:**
 - mirror stages of normal lymphocyte development



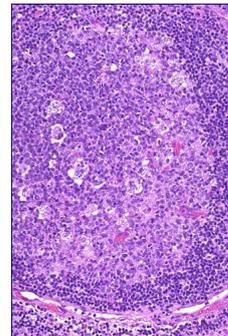

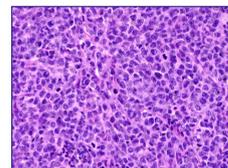

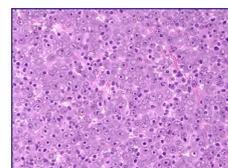

T and B-cell differentiation: Stage-specific surface antigen expression

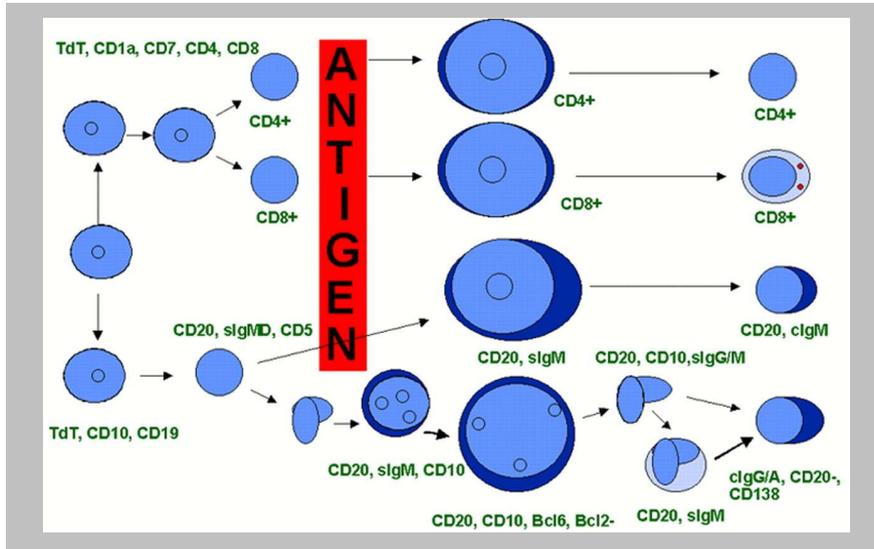

Lymphoid neoplasms: Correlation with normal T or B-cell differentiation



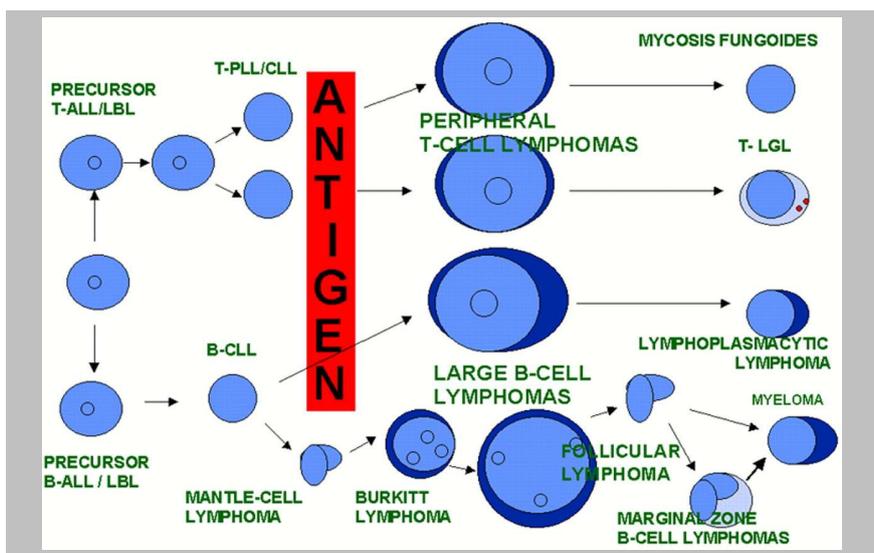

What is lymphoma?

- Clonal malignancy
 - → mutational events cause cells to freeze at a single stage of normal lymphocyte differentiation
- Morphology, immunophenotype & molecular features:
 - mirror stages of normal lymphocyte development
- Resemble normal haematopoietic cells in their:
 - morphology, immunophenotype, molecular genetics



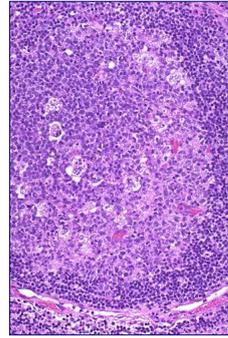

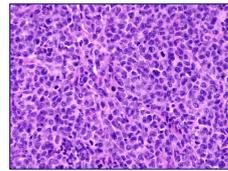

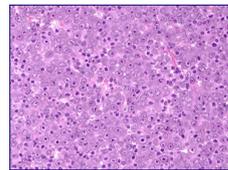

Lymphoma & Leukaemia diagnosis

- Clinical features
- **Morphology**
- Immunophenotype
- Molecular diagnosis

Lymphoma differential diagnosis

- Assess morphology:

- cell size



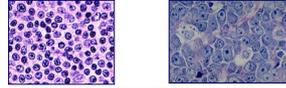

Small vs. Large

- architecture



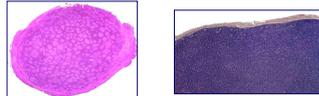

Nodular vs. Diffuse

But...that's not enough!

Lymphoma & Leukaemia diagnosis

- Clinical features
- Morphology
- Immunophenotype
- Molecular diagnosis

Lymphoma differential diagnosis

- Assess morphology:

- cell size



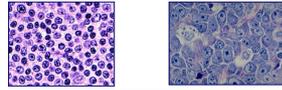

Small vs. Large

- architecture



Nodular vs. Diffuse

- Select appropriate immune panel(s)



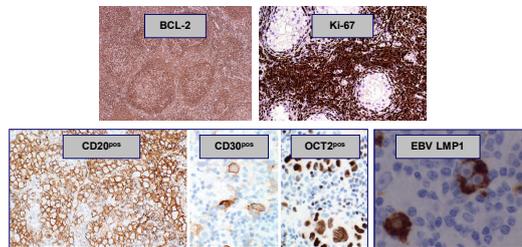

Enlarged lymph node

Is it malignant?



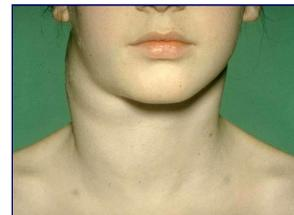

- Emphasis on lymphoma classification
- Reactive vs malignant
 - this is often a more challenging decision
- Use IHC to evaluate lymphoid tissue cytology and architecture
- Correlate immunophenotype with disease entity

International recommendations for lymphoma diagnostics

Danish
lymphoma group

<http://www.lymphoma.dk/index.php?id=56.0.0.1.0.0>

See "Lymfomdiagnostik"

UK: RCPATH / BCSH

<https://www.rcpath.org/resourceLibrary/dataset-for-the-histopathological-reporting-of-lymphomas.html>

...and many more!

What are CD numbers?

Human CD1a



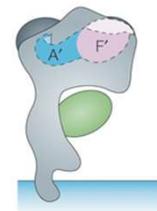

- CD: "clusters of differentiation"
- Classification system for antigens (and antibodies)
- Originally for surface antigens on leucocytes
- Now includes other cells and intracellular antigens (no CD no.)
- 10 workshops since 1982
- Currently > 350 CD antigens

IHC Dogma

(also applies in diagnostic haematopathology)



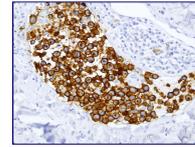

- IHC complements routine staining
- IHC helps characterize cells and architecture
- No single antibody is disease specific
- Antibodies should be used in panels
- Interpret findings in relation to the histology

Diagnostic Applications of IHC 1



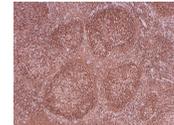

Reactive vs malignant

- Polyclonal vs monoclonal Ig
- Follicular hyperplasia vs follicular lymphoma
- Diff. diagnosis of small cell B-cell lymphomas
 - CLL/SLL vs MALT vs FL vs Mantle cell
- Aggressive B-cell lymphomas
 - DLBCL vs BL vs BL-like / grey-zone NHL
 - DLBCL – ‘cell of origin’ – GCB vs ABC

Diagnostic Applications of IHC 2



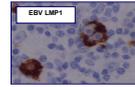

- T-cell lymphoma vs B-cell lymphoma
- T-cell lymphoma vs T-zone hyperplasia
- Hodgkin lymphoma vs NHL
- Hodgkin lymphoma
 - NLPHL vs classical HL
- Lymphoblastic vs. Myeloblastic vs. Burkitt
- Undifferentiated malignant tumor
- Lymphoma prognosis
 - e.g. Ki-67; ALK; c-myc
- Targeted therapy
 - e.g. CD20 / Rituximab; CD30 / Brentuximab; Alemtuzumab (anti-CD52)

Useful antigens in haematopathology

- CD45
- B-cell 'specific'
 - CD19
 - CD20
 - CD79 α
 - Pax-5
 - OCT-2 / BOB1
 - Ig
- T-cell 'specific'
 - CD3
 - CD5
 - CD2
 - CD7
 - CD1a
 - CD4
 - CD8
 - PD-1/CXCL-13 (TFH)

- Other
 - CD30
 - CD10
 - Bcl-2
 - Bcl-6
 - ALK
 - c-myc
 - CD21
 - CD23
 - CD15
 - TdT
 - Cyclin-D1
 - SOX-11
 - CD56
 - TIA-1, granzyme, perforin
 - PDL-1

- Other
 - EBV
 - LMP1
 - EBNA2
 - (EBER)
 - CD56
 - CD57
 - EMA
 - S100
 - CD68
 - CD163
 - CD123

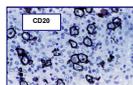

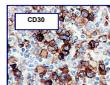

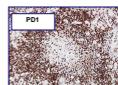

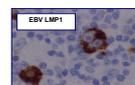

Basic IHC panel for lymphoma diagnosis

- CD45
- CD20
- CD79 α
- (PAX-5)
- (kappa/lambda)
- CD3
- CD5
- CD30
- CD43
- Bcl-2
- Bcl-6
- CD23 (CD21)
- Cyclin-D1
- Ki-67

Basic stains: CD45

- Membrane glycoprotein family
- Positive in all (?) hæmopoietic cells
- Not expressed on non-BM-derived cells
- CD45 isoforms are more lineage specific



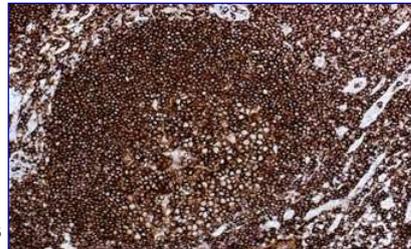

Reactive LN: CD45

- In lymphomas:
 - Most NHLs positive
 - Often/always negative in:
 - Precursor LB
 - Plasma cell neoplasia
 - Anaplastic large cell lymphoma
 - Hodgkins lymphoma:
 - LP: Popcorn cells positive
 - HRS cells in classical HL are negative



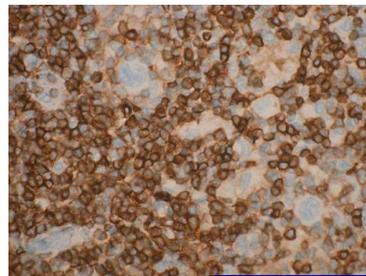

HL, MC: CD45

Basic stain: Immunoglobulin

J. clin. Path., 1974, 27, 14-20

The demonstration of plasma cells and other immunoglobulin-containing cells in formalin-fixed, paraffin-embedded tissues using peroxidase-labelled antibody

C. R. TAYLOR AND J. BURNS

From the Department of Pathology, Gibson Laboratories, Radcliffe Infirmary, Oxford

- IHC-Ig
 - first protocol for IHC in FFPE
 - still one of the hardest to perform & evaluate!



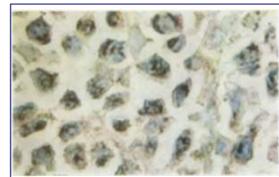

• plasmacytoma
• monoclonal Ig-kappa

Basic stains: Immunoglobulin

- B-cell specific
- Normal $\kappa:\lambda$ ratio ca. 3-4:1
- Monotypic Ig restriction
 - Suggests clonality
 - $>10:1$ or $<0.2:1$ = restriction
- Cytoplasmic Ig easily shown
- In lymphomas:
 - Cy Ig:
 - lymphoplasmacytic; myeloma; MZL; DLBCL, FL
 - Surface Ig



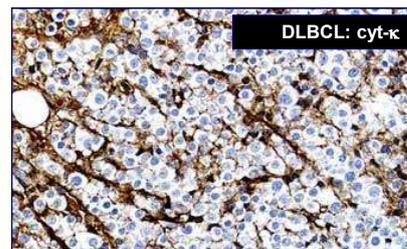

Basic stains: Immunoglobulin

- **Surface Ig**
 - B-NHL clonality
 - Requires sensitive, optimised technique
 - Interpretation difficult (serum Ig)



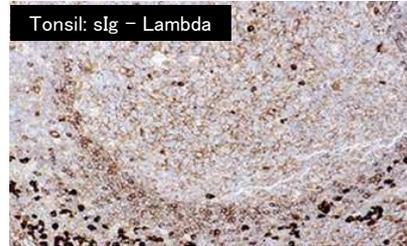

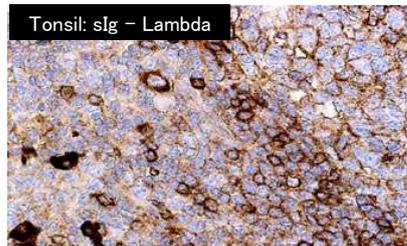

Basic stains: CD20

- **Many B-cell neoplasms**
- **Negative in:**
 - early precursor B-LB
 - plasma cell neoplasms
- **Negative in T-cell lymphomas**
 - rare cases positive
- **Hodgkins lymphoma**
 - HL-LP: 90% positive
 - Other types – variably positive (10% - 30%; not all HRS cells)
- **Predictive marker for Rituximab therapy**
 - may be aberrantly lost after treatment with Rituximab

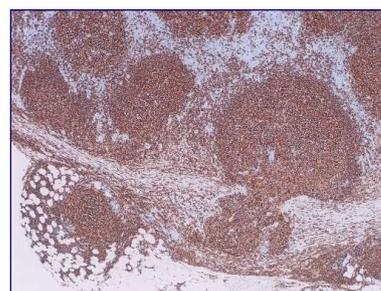

Usual staining pattern of B-cell neoplasms

	CD20	CD79	CD5	CD23	CD10	CD30	CD15	CyclinD1
Precursor B-cell neoplasms								
Precursor B-lymphoblastic leukaemia/lymphoma	-	+/-	-	-	+	-	-	-
Mature B-cell neoplasms								
B-cell chronic lymphocytic leukaemia/lymphoma	+	+	+	+	-	-	-	-
B-cell prolymphocytic leukaemia	+	+	-	+/-	-	-	-	-/+
Lymphoplasmacytic lymphoma	+	+	-	-/+	-	-	-	-
Mantle cell lymphoma	+	+	+	-	-	-	-	+
Follicular lymphoma,	+	+	-	-/+	+	-	-	-
Marginal zone B-cell lymphoma of mucosa associated lymphoid tissue type	+	+	-	-	-	-	-	-
Nodal marginal zone lymphoma +/- (monocytoid B-cells)	+	+	-	-	-	-	-	-
Splenic marginal zone lymphoma	+	+	-	-	-	-	-	-
Hairy cell leukaemia	+	+	-	-	-	-	-	-
Plasmacytoma	-	+	-	-	-	-/+	-	-
Plasma cell myeloma	-	+/-	-	-	-	-/+	-	-
Diffuse large B-cell lymphoma	+	+	-/+	-/+	-/+	-/+	-	-
Mediastinal (thymic)	+	+	-	+/-	-/+	-/+	-/+	-
Intravascular	+	+	-/+	-	-/+	-/+	-	-
Primary effusion lymphoma	-	+	-	-	-	+	-	-
Burkitt's lymphoma	+	+	-	-	+	-	-	-

Key

- +/- The lymphoma cells are commonly but not always positive
- /+ The lymphoma cells are usually but not always negative



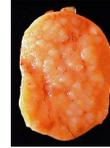

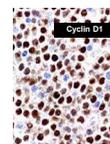

Small cell B-Cell lymphomas: Differential Diagnosis

Small lymphocytic NHL



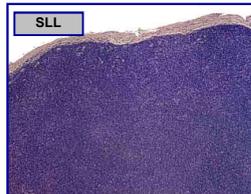

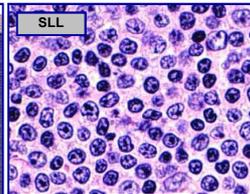

?

Mantle cell NHL





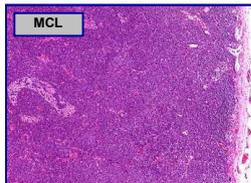

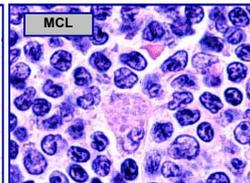

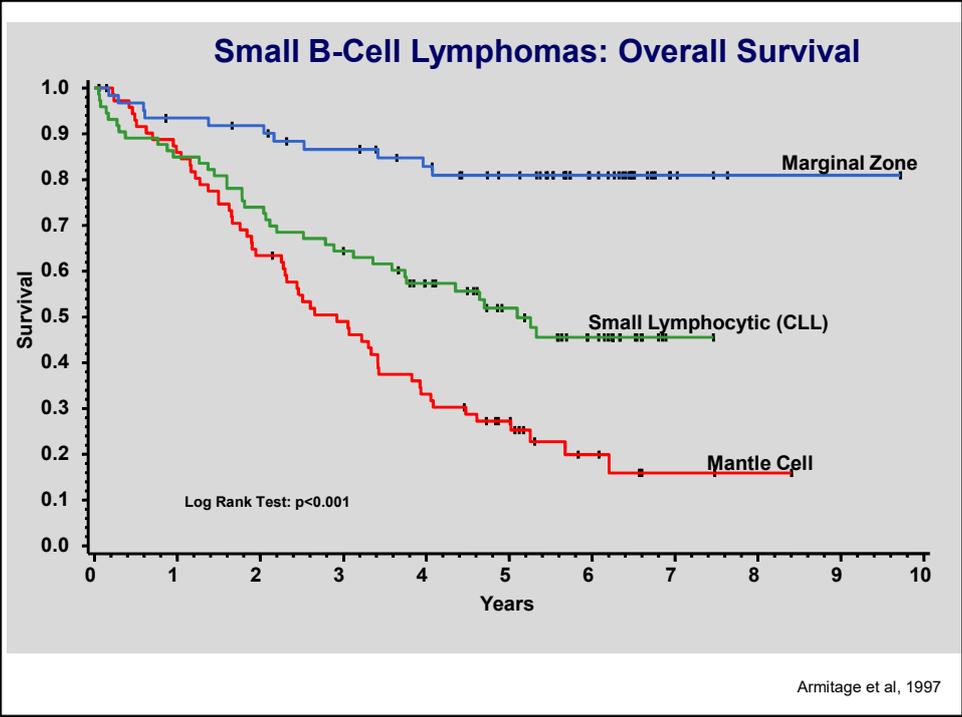

B-cell Small Lymphocytic Lymphoma (CLL)

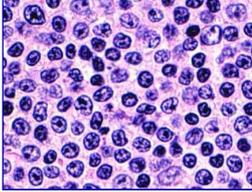

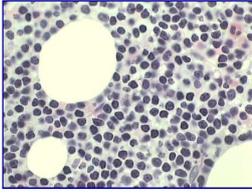

Morphology

- small lymphocytes
- proliferation centres

Immunology

- surface IgMD weak +
- CD19, 20, 79a +
- CD5 +
- CD23 +
- CD10, CycD1 -

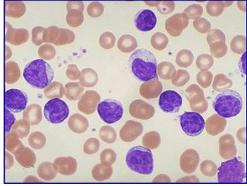

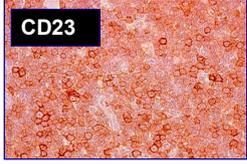

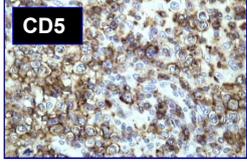

Mantle Cell Lymphoma

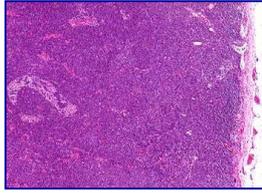

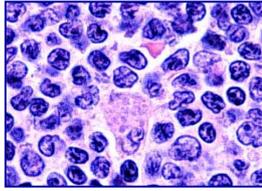

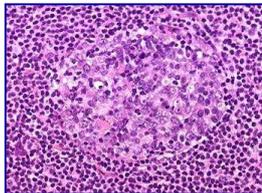

Morphology

- small-medium lymphocytes
- cleaved / irregular
- blastoid variant
- nodular / mantle / diffuse

Immunology

- surface Ig +
- CD19, 20, 22, 79a +
- CD5 +
- CD23 -
- Cyclin D1 +
- CD10 -

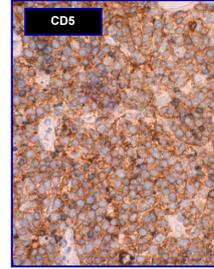

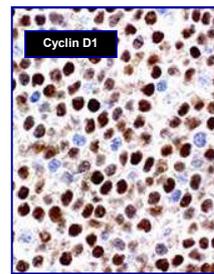

Immunophenotype: Small B-Cell Lymphomas

	CD20	CD79A	CD10	CD23	CD5	CD43	bcl-2	CyclinD1	TdT
CLL	+	+	-	+	+	+	+	-	-
FL	+	+	+	-	-	-	+	-	-
MCL	+	+	-	-	+	+	+	+	-
LPL	+	+	-	-	-	- / +	+	-	-
MZL	+	+	-	-	-	- / +	+	-	-
SMZ	+	+	-	-	-	- / +	+	-	-
MALT	+	+	-	-	-	- / +	+	-	-
HCL	+	+	-	-	-	-	+	-	-
BLB	- / +	+	+ / -	+ / -	-	-	+	-	+

Basic stains: CD5

- Modulates T & B cell signalling
- Pan-T cell marker
 - 95% thymocytes
 - 100% post-thymic T-cells
 - ↑ expression with maturity
- Minor population normal B-cells:
 - ca. 10%+ peripheral B-cells
 - ↑ in autoimmunity
- Lymphomas:
 - 90% T-cell neoplasias
 - B-cell NHL
 - B-CLL / SLL (90%)
 - Mantle cell NHL (90%)
 - 10%+ DLBCL



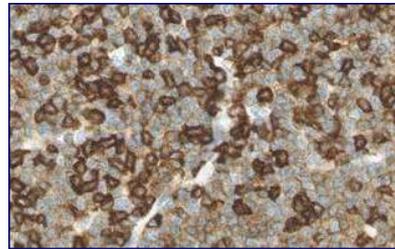

- B-CLL
- B-cells 'dim'
- reactive T-cells 'strong'

Basic stains: Cyclin D1

- cyclin family
 - control cell cycle
- normal proliferating cells, e.g. basal epidermal cells positive
- variable clone sensitivity
- *Bcl-1* gene product at 11q13
- upregulated in cells with t(11;14)
- >90% MCLs positive (nuclear)
- 15% myelomas positive (nuclear)



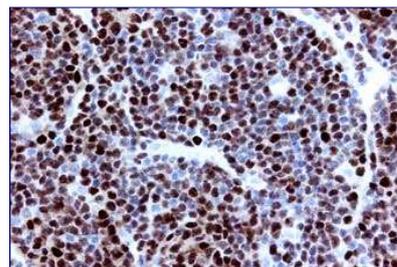

Mantle cell NHL: cyclin-D1

Follicular Lymphoma

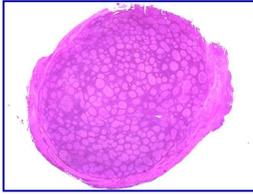

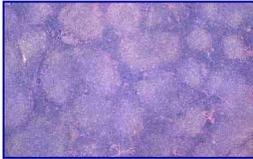

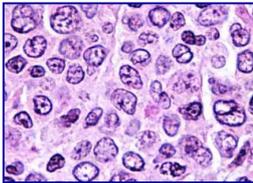

Morphology

- germinal centre cells
- CBs & CCs
- follicular

Immunology

- surface Ig +
- CD19, 20, 22, 79a +
- BCL-2 +
- CD10 +/-
- Bcl-6 +
- CD5 -



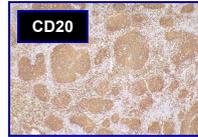

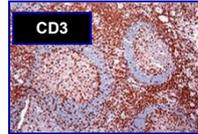

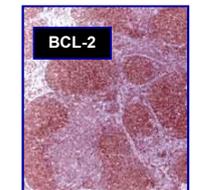

Basic stain: bcl-2

- Apoptosis inhibitor
- Nuclear and cytoplasmic stain
- Normal:
 - Mature B- and T-cells
 - Negative in cortical thymocytes and germinal centre cells
- In lymphoma:
 - Positive in most peripheral B-NHL and T-NHL
 - Negative in BL
 - Associated with, but not specific for t(14;18)
 - Positive in neoplastic germinal centres
 - Often negative in skin lymphoma
 - Ca 10% of follicular lymphomas re bcl-2 negative



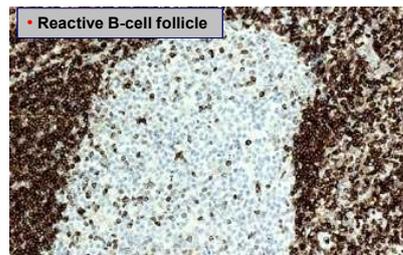

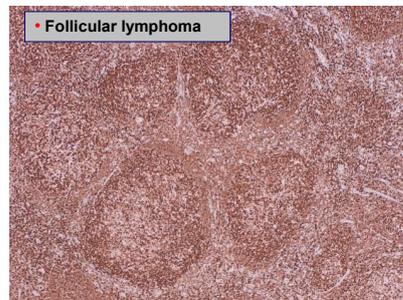

Original Paper

Lack of Bcl-2 expression in follicular lymphoma may be caused by mutations in the *BCL2* gene or by absence of the t(14;18) translocation

Margit Schraders,^{1*} Daphne de Jong,² Philip Kluin,³ Patricia Groenen¹ and Han van Krieken¹



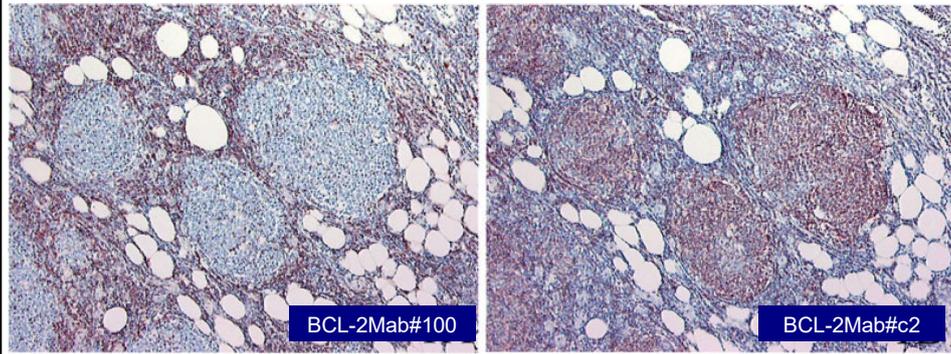

Diffuse Large B-cell Lymphoma

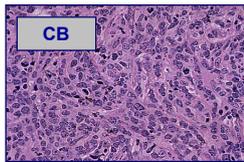

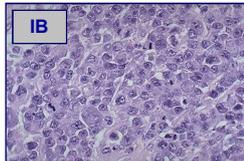

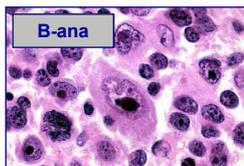

Morphology

- large cells
- nucleoli
- diffuse

Immunology

- surface Ig +/-
- cytoplasmic Ig -/+
- CD19, 20, 22, 79a +
- CD30 -/+
- CD38, CD138 pc
- CD5 10%
- CD10 40%
- bcl6 79%
- mum1 50%



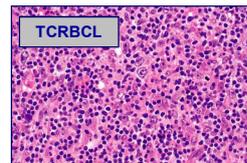

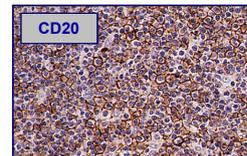

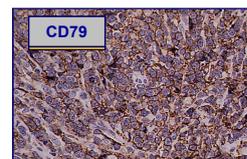

Basic stain: Ki- 67

- Nuclear protein
- Expressed in all cell cycle stages except G0
- In lymphomas:
 - Often (but not always) correlates to:
 - indolent vs. aggressive vs. highly aggressive NHL
 - Prognosis?
 - Characteristic pattern in HRS cells in HL



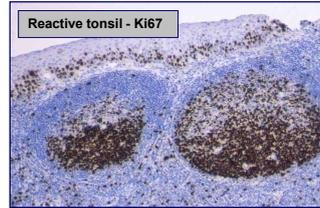

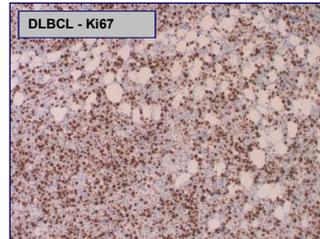

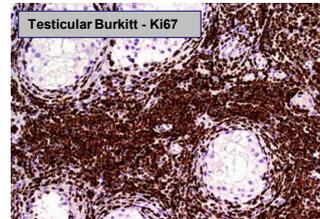

Basic stain: Bcl-6

- Nuclear protooncogene product
- Normal:
 - germinal centre cells
- In lymphomas:
 - follicular lymphoma
 - most BL
 - variable DLBCL
 - 'cell of origin' staining in DLBCL
 - HL-LP (not classical)
 - SLL, MCL, MZL, HCL: negative



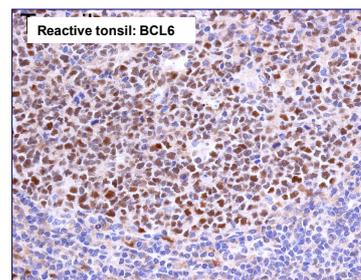

IHC for DLBCL

Add to basic panel:

- CD10
- CD138
- MUM1

Basic IHC panel for lymphoma diagnosis

- CD45
- CD20
- CD79a
- PAX5
- (appa/lambda)
- CD3
- CD5
- CD30
- CD43
- Mcl-1
- Mcl-6
- CD33 (CD71)
- Cyclin-D1
- Ki-67

Secondary stain: CD10

- >90% precursor B-LB (membrane & paranuclear stain)
- ca. 25% precursor T-LB
- Burkitt lymphoma
- Follicular lymphoma
 - Interfollicular CD10+ cells suggests lymphoma
- Some DLBCL
 - 'Cell of origin' algorithm in DLBCL
 - GCB vs ABC



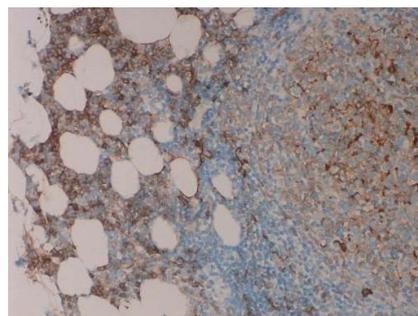

- Follicular lymphoma – CD10
- Interfollicular tumour cells

Large B-cell Lymphomas Molecular Variants

- Gene profiling identified 2 types of DLBCL (*Cell Of Origin – COO*)
 - Germinal Centre B-cell
 - Activated B-cell
- Molecular profiling not applicable in routine setting
- IHC
 - surrogate molecular profiling
 - Hans 'cell of origin' classifier



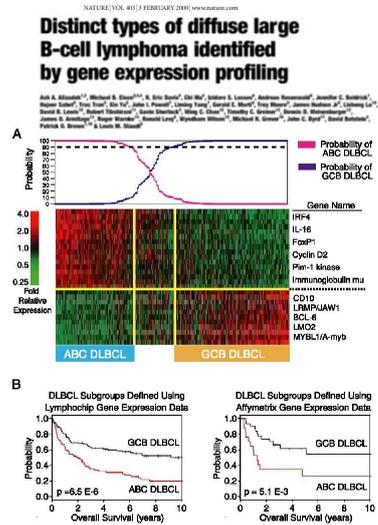

DLBCL - the HANS Classifier: Germinal centre (GC) & Activated B cell (ABC) types



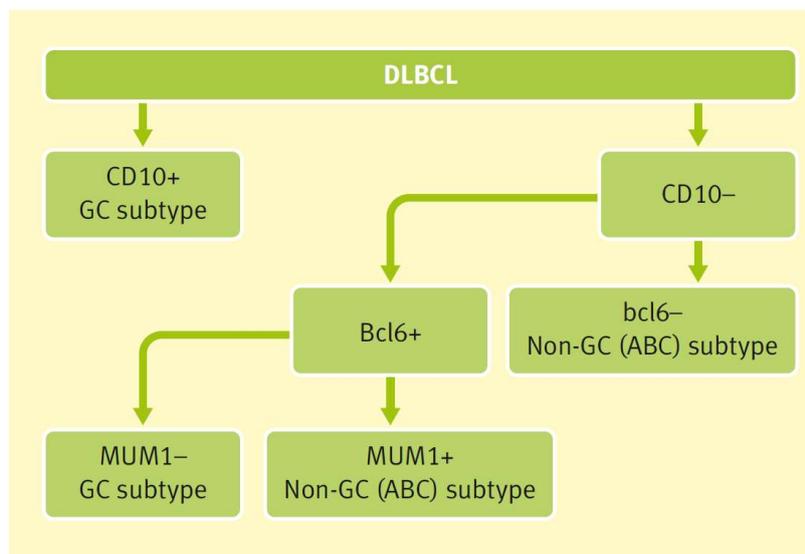

DLBCL - 'cell of origin': Competing IHC classifiers

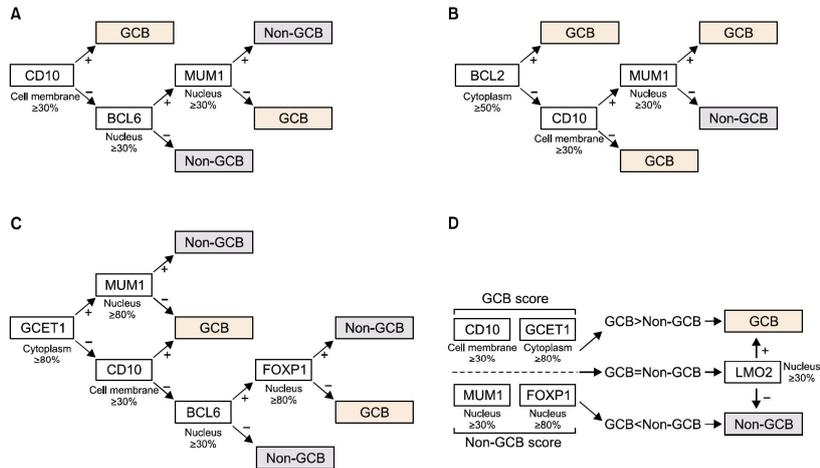

Fig. 2. Summary of the (A) Hans, (B) Muris, (C) Choi, and (D) Tally algorithms, and criteria for a positive signal for individual immunohistochemical markers (below or to the right of the white-filled box). Note that the positive criterion for MUM1/IRF4 in the Choi algorithm (more than 80%) is different from that of the other algorithms (more than 30%).

Immunophenotyping in Aggressive B-NHL

	CD20	CD79a	CD5	CD10	CD23	Ki67	TdT	bcl-2	CyclinD1
Diffuse large B	+	+	-/+	-/+	-	<90%	-	+/-	-
Burkitt	+	+	-	+	-	>95%	-	-	-
Blastic mantle cell	+	+	+	-	-	<90%	-	+/-	+
B lymphoblastic	+	+	-	+	-	<90%	+	+/-	-
Blastic myeloma	-	+	-	-	-	<90%	-	+/-	-/+

OFTEN TRICKY!!



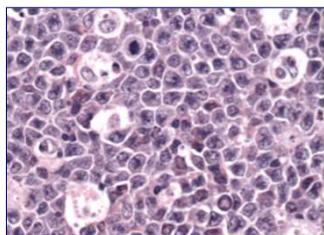

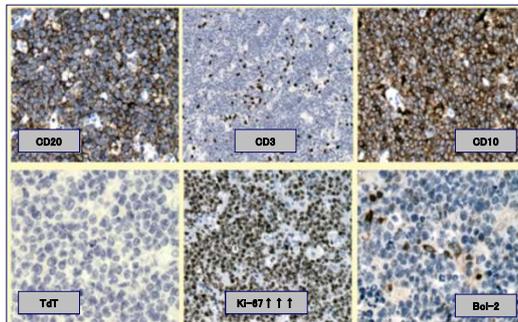

- DLBCL-like morphology
- BL-like immunophenotype (BCL2^{neg})
- ↑ ↑ proportion of double-hit B-NHL (e.g. c-myc / bcl-2 rearranged)

IHC for c-myc and bcl-2 identifies double-hit & double-expressor B-NHL

VOLUME 30 · NUMBER 28 · OCTOBER 1 2012

JOURNAL OF CLINICAL ONCOLOGY

ORIGINAL REPORT

Immunohistochemical Double-Hit Score Is a Strong Predictor of Outcome in Patients With Diffuse Large B-Cell Lymphoma Treated With Rituximab Plus Cyclophosphamide, Doxorubicin, Vincristine, and Prednisone

Tina Marie Green, Ken H. Young, Carlo Visco, Zijun Y. Xu-Monette, Atilio Orazi, Ronald S. Go, Ole Nielsen, Ole V. Gadeberg, Torben Mouris-Andersen, Mikael Frederiksen, Lars Møller Pedersen, and Michael Boe Møller



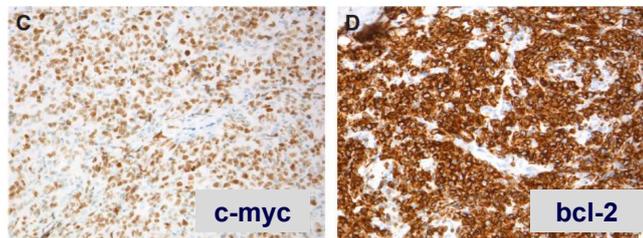

Updated Lymphoma Classifications – 2022

Recent major immunophenotypic changes:

Diffuse large B-cell lymphoma

- COO – *cell of origin* analysis now required
 - to distinguish GCB vs ABC/non-GC types
 - either by gene expression profiling or **immunohistochemistry**
- IHC for MYC and BCL2 expression
 - to identify “*double-expressors*”

Hodgkin lymphoma: differential diagnosis

	CD20	CD79a	T-cell antigen	CD4 CD8	CD30	CD15	EMA
Nodular lymphocyte predominant HL #	+	+	-	-	-/+	-	+
Classical HL	-/+	-/+	-	-	+	+	+
T-cell rich large B-cell lymphoma	+	+	-	-	-	-	-
Anaplastic large cell lymphoma	-	-	+/-	CD8>CD4> CD4&8 -ve	+	-	+

AKA: Nodular lymphocyte predominant B-cell lymphoma

Key

+/- The lymphoma cells are commonly but not always positive

-/+ The lymphoma cells are usually but not always negative

Hodgkin lymphoma, MC: CD45



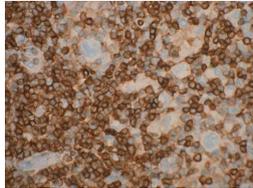

Hodgkins lymphoma, LP: CD20

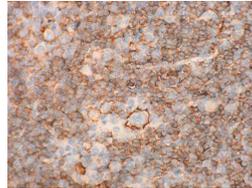

Classical Hodgkin lymphoma, MC: CD30



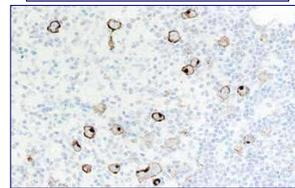

Basic stain: CD30

- TNF-R family
- 'Ki-1 antigen'
- Activation antigen
- Normal expression:
 - activated parafollicular immunoblasts
 - virally infected cells (EBV)
 - some clones stain plasma cells (Ber-H2)
- Pattern:
 - Membrane with dot-like Golgi



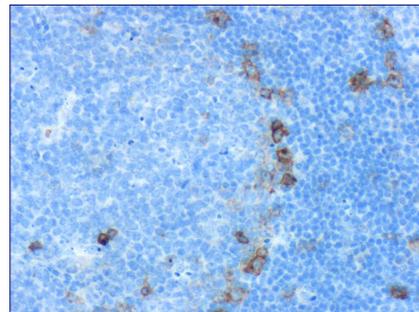

Reactive LN: activated B-cells

HL vs ALCL: Immunophenotype

	HL	ALK - pos T/null - ALC	ALK - neg T/null - ALC
ALK	-	+	-
EBV	> 40 %	-	-
CD30	+	+	+
CD15	ca. 90 %	< 5 %	- / +
EMA	-	ca. 50 %	ca. 50 %
PAX5	> 80 %	-	-
CD20	ca. 25 %	-	-
CD3	ca. 2 %	+ / -	+ / -
CD45	-	ca. 50 %	ca. 50 %
CD43	-	most +	most +
Granzyme/ perforin	10 – 20 %	ca. 90 %	ca. 70 %
TCR genes	G	R	R
Ig genes	R (single cell)	G	G

Secondary stain: EBV

- Most viral antigens not relevant
- Latent membrane protein 1
 - Normal primary infection (IM)
 - Latency patterns II and III
 - HRS-cell-like morphology
- EBNA2
 - Nuclear reaction
 - Normal primary infection (IM)
- In lymphoma:
 - **Hodgkin lymphoma:**
 - Classical types: 25% - 50% positive in HRS cells: LMP1+ EBNA2-
 - HL-LP: L&H/Popcorn cells negative
 - EBV+ immunodefect associated lymphomas
 - Variable (diagnostically useful) latency patterns
 - Sporadic B-NHL
 - Ca. 5% (EBV+ DLBCL, NOS)
 - T cell lymphomas
 - Variably positive (5% - 100% depending on type)
 - ALCL are negative

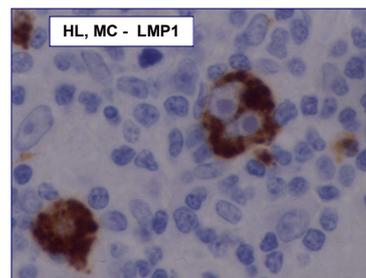

T-cell lymphoma: immunophenotype

Complex!

Basic stain: CD3

- transmembrane molecule
- Ig superfamily
- part of T-cell receptor
- most specific T-cell marker
- pan-T cell marker
 - thymocytes: cyt. → membrane
 - most post-thymic T-cells
 - activated NK-celler



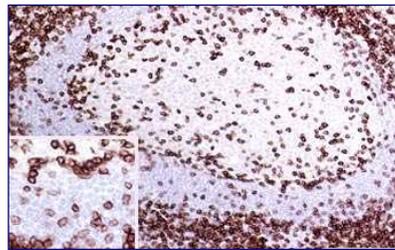

Reactive LN: CD3

CD3 in lymphoma

- >90% peripheral TCLs
- Primitive precursor T-LB in cytoplasm
- B-cell lymphomas negative
- Hodgkin lymphoma negative
- (NK-lymfomer: cyt. expression)



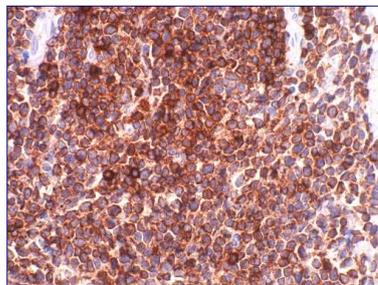

- Precursor T-LB
- CD3-cyt

IHC for PTL

Add to basic panel:

- CD1a
- CD2
- CD4
- CD7
- CD8
- CD3epsilon, TdT, CD43
 - T-LB?
- CD10, CD21, CD23, PD-1
 - AILD?
- CD56, CD57, perforin, granzyme B, TIA-1
 - NK/NK-like?
- PD1 (and other T-follicular helper cell markers)
- EBV

Basic IHC panel for lymphoma diagnosis

- CD45
- CD20
- CD79a
- PAX5
- Ki67
- CD3
- CD5
- CD30
- CD45
- Bcl-2
- Bcl-6
- CD20 (CD20)
- Cyclin-D1
- Ki-67

**Secondary stain:
Anaplastic lymphoma kinase (ALK, CD246)**

- Normal tissues only in CNS
- In neoplasia:
 - ALCL with t(2;5) or other translocation
 - positive prognostic factor
 - cellular localisation varies with partner gene
 - ALK-ve B-cell NHL (rare)
 - Negative in primary cutaneous ALCL



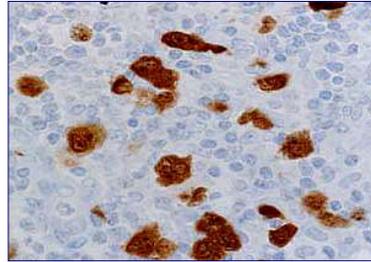

ALK-positive ALCL

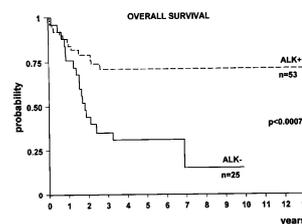

Fig 4. Overall survival of ALK+ versus ALK- lymphoma.

Blood, Vol 93, No 8 (April 15), 1999: pp 2697-2706

**Secondary stain:
Terminal deoxynucleotidyl transferase (TdT)**

- Nuclear protein involved in DNA synthesis
- Normal expression:
 - early thymocytes
 - pre-B and pre-pre-B cells
- In lymphomas:
 - stem cell leukaemias
 - most (>90%) precursor LBs
 - negative in most peripheral TCLs
 - some AMLs (up to 20%)

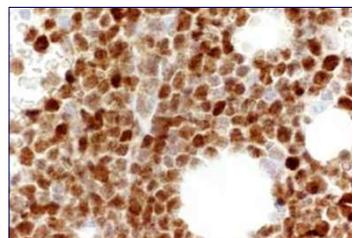

Basic stain: CD21

- Membrane glycoprotein
- Normal:
 - Mature B cells
 - mantle zone & marginal zone B cells
 - Lost on B-cell activation
 - Follicular dendritic reticulum cells – in GCs
- C3d/EBV receptor
- In lymphomas:
 - most follicular lymphomas
 - some other B-cell NHL
 - FDC network in GC-derived tumours
 - MCL, HL, AILD



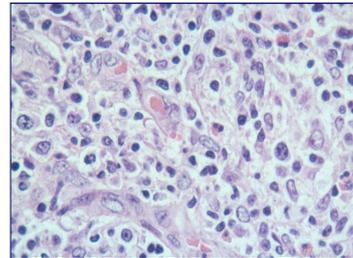

• AILD-T-cell lymphoma



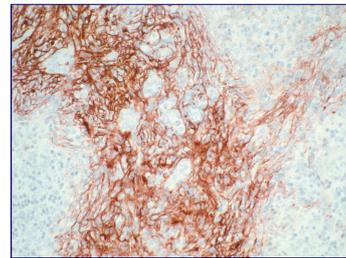

• AILD-T-cell lymphoma: CD21

Basic stain: CD21

- Membrane glycoprotein
- Normal:
 - Mature B cells
 - mantle zone & marginal zone B cells
 - Lost on B-cell activation
 - Follicular dendritic reticulum cells – in GCs
- C3d/EBV receptor
- In lymphomas:
 - most follicular lymphomas
 - some other B-cell NHL
 - FDC network in GC-derived tumours
 - MCL, HL, **AILD**



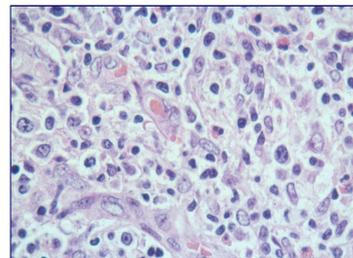

• AITL-T-cell lymphoma



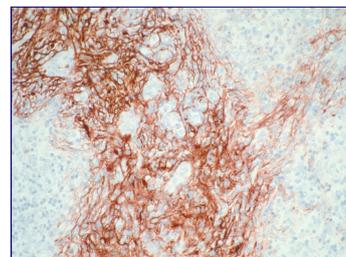

• AITL-T-cell lymphoma: CD21

Nodal PTCL - immunophenotype

	PTCL, NOS	AITL	ALCL ALK +	ALCL ALK -	ATLL	MF	T-PLL	EATL
CD2	+	+	-/+	-/+	+	+	+	+
CD3	+	+	-/+	-/+	+	+	+	+
CD4	+/-	+	-/+	-/+	+	+	+/-	-
CD5	+/-	+	-	-	+	+	+	-
CD7	+/-	-/+	-	-	-	-	+	-
CD8	-/+	-	-	-	-	-	-/+	-/+
CD10	-	+/-	-	-	-	-	-	-
CD25	-/+	-	+	+	+	-/+	-	-/+
CD30	-/+	-	+	+	-/+	-/+	-	-/+
CD45RO	+	+	+	+	+	+	+	+
CD56	-/+	-	-/+	-	-	-	-	-/+
ALK	-	-	+	-	-	-	-	-
CXCL13	-	+/-	-	-	-	-	-	-
PD1	-/+	+	-	-	-	-	-	-
TCR-β	+/-	+	-	-	+	+	+	+/-
FOXP3	-/+	-	-	-	+/-	+	-/+	-
TCL1	-	-	-	-	-	-	+	-
TIA-1	-/+	-	+/-	+/-	-	-	-	+
GranB	-/+	-	+/-	+/-	-	-	-	+

+: Expressed, +/-: frequently expressed, -/+: expressed in a minority of cases, -: not expressed.

T-cell lymphomas of TFH cell origin

- TFH = T follicular helper cells
- Recently recognized
- Important subset of nodal PTCLs
 - e.g. AITL
- Express TFH-cell markers:
 - PD1 (CD279)
 - CD10
 - CXCL13
 - BCL6
 - ICOS



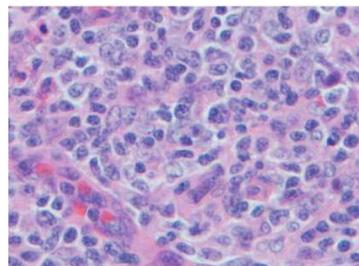

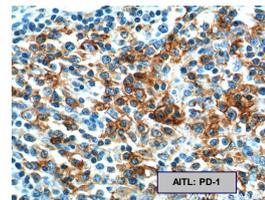

Oncogenes/ Tumor Suppressor Genes Evaluation by Immunohistochemistry

- **Bcl-2: Follicular lymphoma, t(14;18)**
 - antigen expression not specific for translocation
- **Cyclin D1: Mantle cell lymphoma, t(11;14); myelomas (15%)**
- **p53: Progression in lymphomas, high grade lymphomas**
- **Bcl-6: Germinal center origin**
 - 'cell of origin' staining in DLBCL
- **c-myc**
 - Prognosis in DLBCL
 - 'double hit' & 'double-expressor' lymphomas (with Bcl-2)
- **ALK-1: ALCL; NPM/ALK (t2;5)**
- **CD99: Lymphoblastic, myeloblastic**



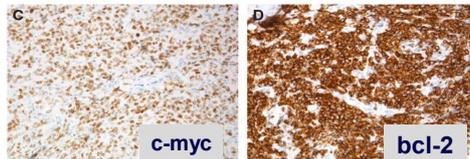

IHC for lymphoma vs other Add to basic panel:

Basic IHC panel for lymphoma diagnosis

- CD45
- CD20
- CD79c
- (PAX-5)
- (leukocyte/lymphoid)
- CD3
- CD5
- CD20
- CD43
- Bcl-2
- Bcl-6
- CD23 (CD21)
- Cyclin-D1
- Ki-67

- **panCK**
- **S-100**
- **Melan-A**

IHC for lymphoid vs myeloid Add to basic panel

Basic IHC panel for lymphoma diagnosis

- CD45
- CD20
- CD79a
- PAX-5
- (appa/lambda)
- CD3
- CD5
- CD30
- CD43
- Mcl-1
- Bcl-6
- CD33 (CD71)
- Cyclin-D1
- Ki-67

- Myeloperoxidase
- CD43
- CD68
- CD163
- CD33
- (CD14, CD15, CD34, CD61, glycophorin C)

Myeloid Sarcoma



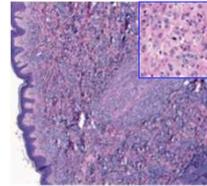

CD33



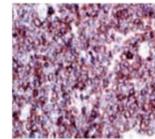

Myeloid sarcoma: testis



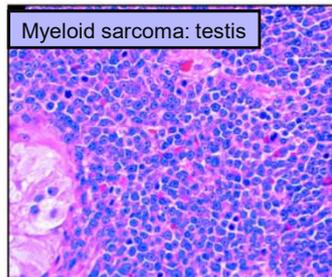

Myeloid sarcoma: testis



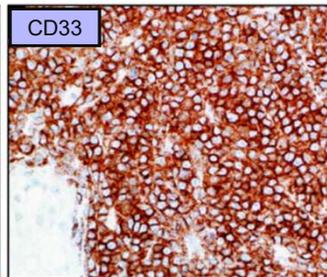

CD33



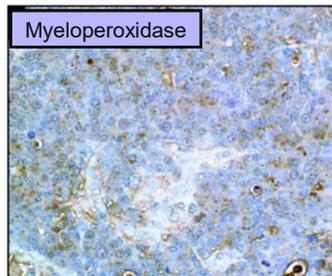

Myeloperoxidase

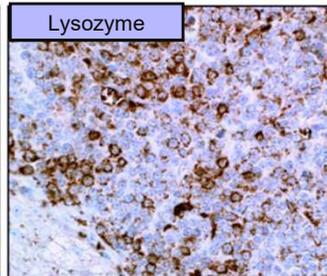

Lysozyme

Targeted therapy

- **Rituximab (anti-CD20)**

- B-cell NHL



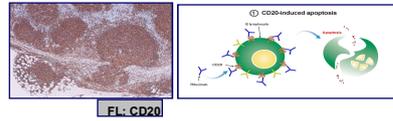

- **Brentuximab (anti-CD30)**

- HL
- ALCL
- CD30+ DLBCL



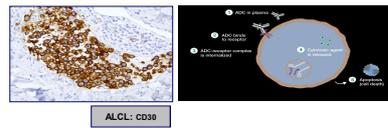

- **Alemtuzumab (anti-CD52)**

- B-CLL
- T-cell lymphoma



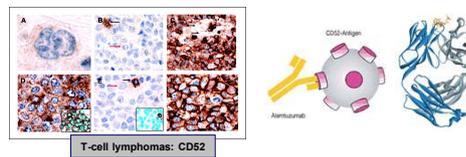

Immune checkpoint inhibitory therapy?

- **PD-1 AILD**



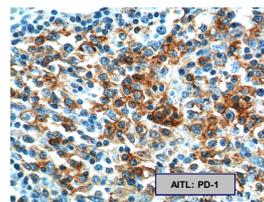

- **Hodgkin**

- PD-L1
- PD-1



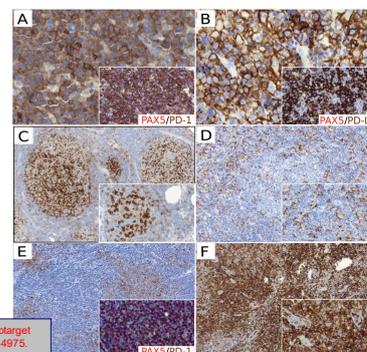

Gravelle P, et al. *Oncotarget* 8:27 (2017): 44960-44975.

